AUTO 10mm/mV

10mm/mV

10mm/mV



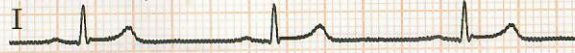

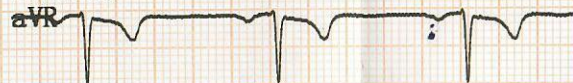

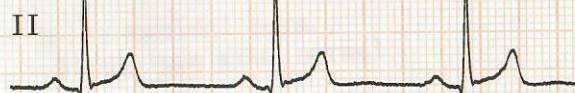

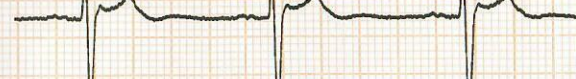

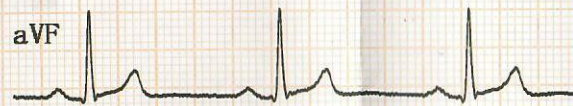

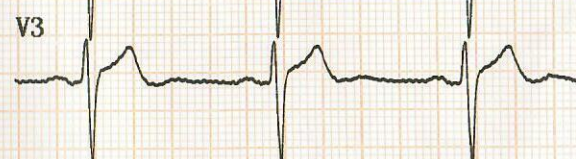

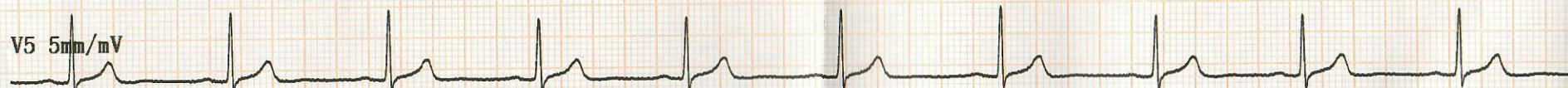

25mm/s AC50Hz+EMG35Hz+DFT

80mmx20m-30m

Médecin MED-VIE



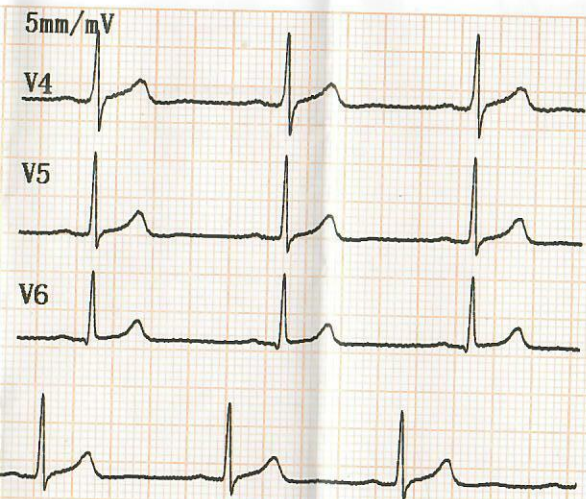

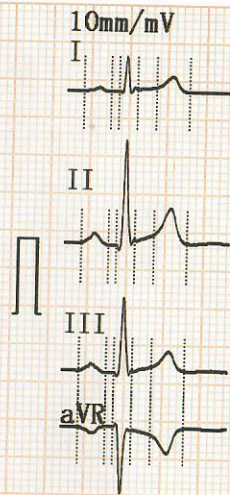

25mm/s



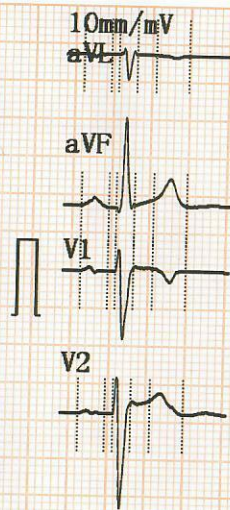

80mmx20m-30m



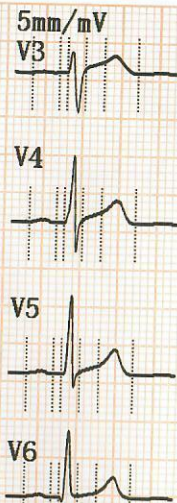

medvie

1970-04-01 01:00

ID: EHC/19

Nom: NABE Aboouacav Sidiki

Sexe: M Age: 30ans

Taille: cm Poids: kg

SYS: 116 mmHg

DIA: 65 mmHg

FC	[bpm]	:61
Intervalle PR	[ms]	:185
Durée P	[ms]	:142
Durée QRS	[ms]	:97
Durée T	[ms]	:177
QT/QTc	[ms]	:377/380
Axe P/QRS/T	[deg]	:73.0/72.0/66.3
R(V5)/S(V1)	[mV]	:2.04/0.89
R(V5)+S(V1)	[mV]	:2.93

<< Conclusions >>

Ryth. sinusoïdal norm.;
Axe électrique cour normal;

****Le rapport doit être confirmé par un médecin****

Médecin MED-VIE