AUTO 10mm/mV



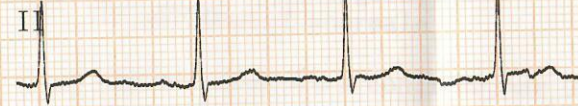

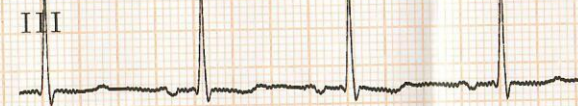

10mm/mV



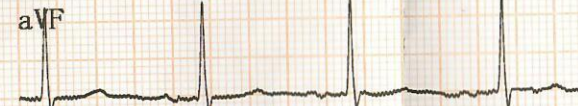

10mm/mV



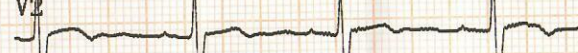

V5 10mm/mV



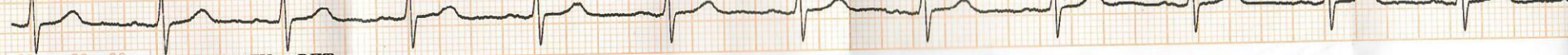

25mm/s AC50Hz+EMG35Hz+DFT



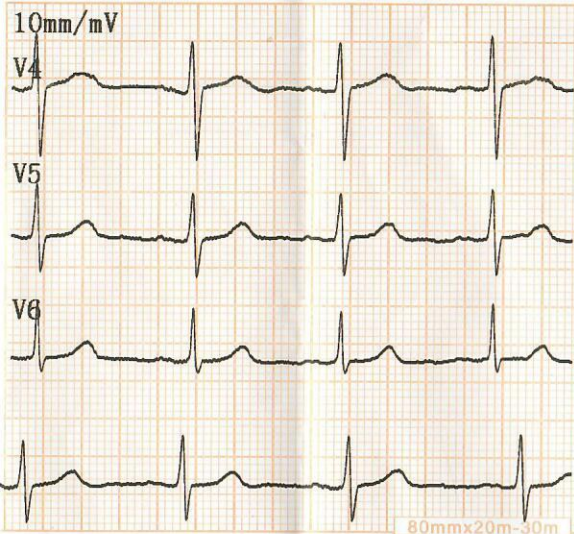

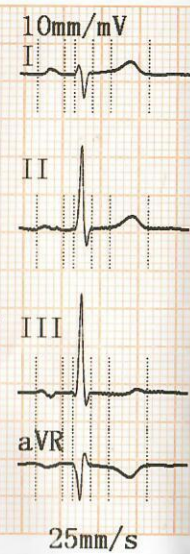

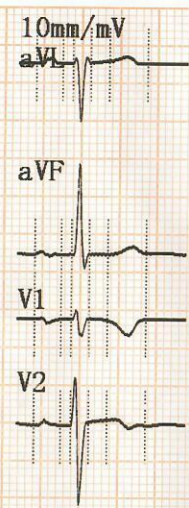

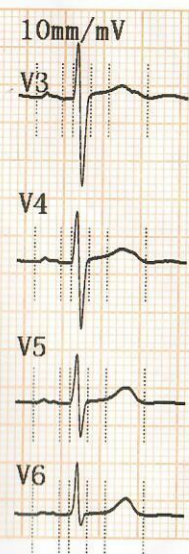

medvie
 1970-04-05 00:35
 ID: _____
 Nom: _____
 Sexe: _____ Âge: _____
 Taille: _____ cm Poids : _____ kg
 SYS: _____ mmHg
 DIA: _____ mmHg

FC	[bpm]	:70
Intervalle PR	[ms]	:195
Durée P	[ms]	:140
Durée QRS	[ms]	:95
Durée T	[ms]	:205
QT/QTc	[ms]	:397/431
Axe P/QRS/T	[deg]	:-9.4/98.1/26.5
R(V5)/S(V1)	[mV]	:0.64/0.22
R(V5)+S(V1)	[mV]	:0.86

<< Conclusions >>

Ryth. sinusoïdal norm. ;
Dévia. ax. droite légère;
III aVF Onde T anormale;

****Le rapport doit être confirmé par un médecin****

Médecin _____

80mm