AUTO 10mm/mV

I



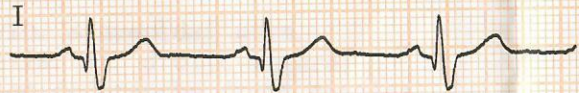

II



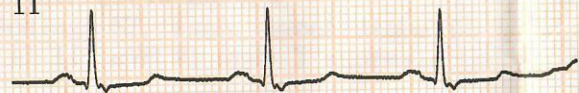

III



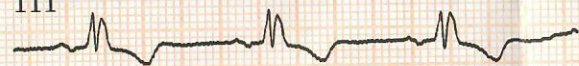

10mm/mV

aVR



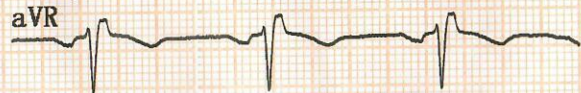

aVL



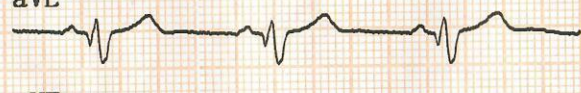

aVF

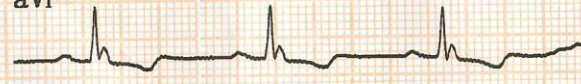

10mm/mV

V1



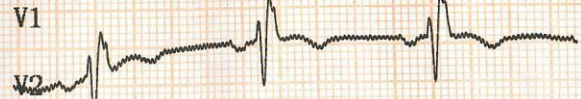

V2



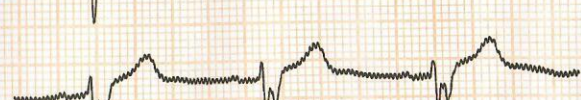

V3



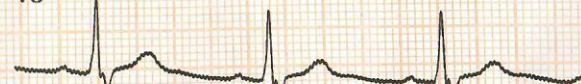

V5 10mm/mV



25mm/s AC50Hz+EMC53Hz



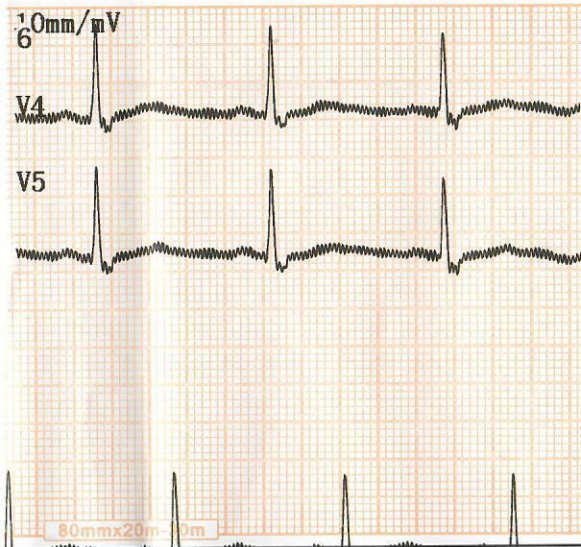

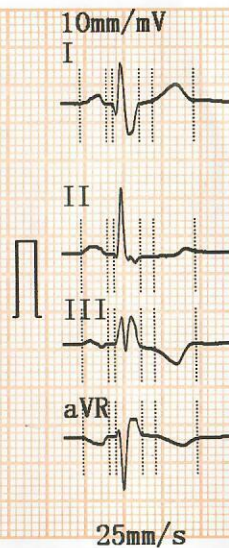

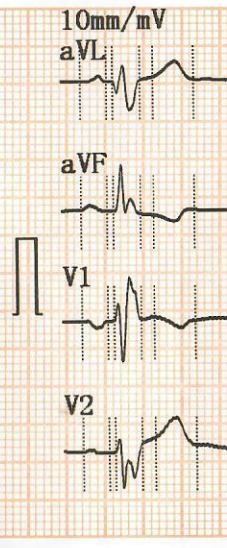

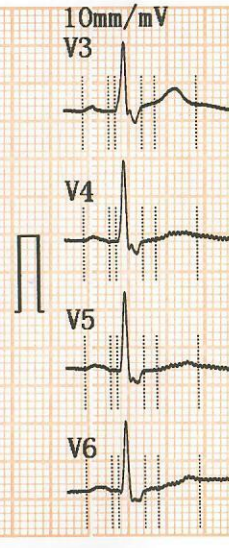

medvie
1970-03-07 00:04

03/10/2024

ID:

Nom: **PIERRE JOSEPH**

Sexe: **58ans** Age: **H.**

Taille: _____ cm Poids : _____ kg

SYS: _____ mmHg

DIA: _____ mmHg

FC	[bpm]	:68
Intervalle PR	[ms]	:170
Durée P	[ms]	:137
Durée QRS	[ms]	:142
Durée T	[ms]	:217
QT/QTc	[ms]	:430/458
Axe P/QRS/T	[deg]	:33.3/113.8/-30.6
R(V5)/S(V1)	[mV]	:1.01/0.54
R(V5)+S(V1)	[mV]	:1.55

<< Conclusions >>

Ryth. sinusoïdal norm. ;
Dévia. ax. droite légère;
Bloc de branche droit complet;
IM lat. élevé ancien;
Décalage ST, isch. myocardique inférieure légère;
II III aVF V1 Onde T anormale;

****Le rapport doit être confirmé par un médecin****

Médecin

Redine

80mmx20m-30m