

AUTO 10mm/mV

I



II



III



V5 10mm/mV



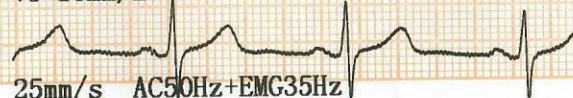

25mm/s AC50Hz+EMG35Hz

10mm/mV

aVR



aVL

aVF

10mm/mV

V1



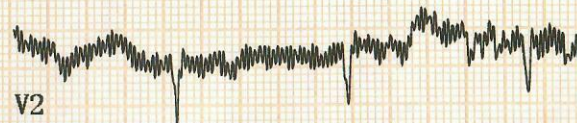

V2



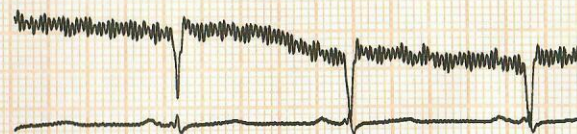

V3



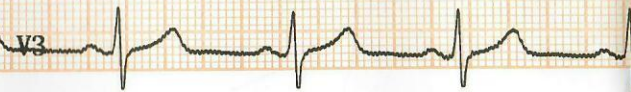

80mmx20mm 30m



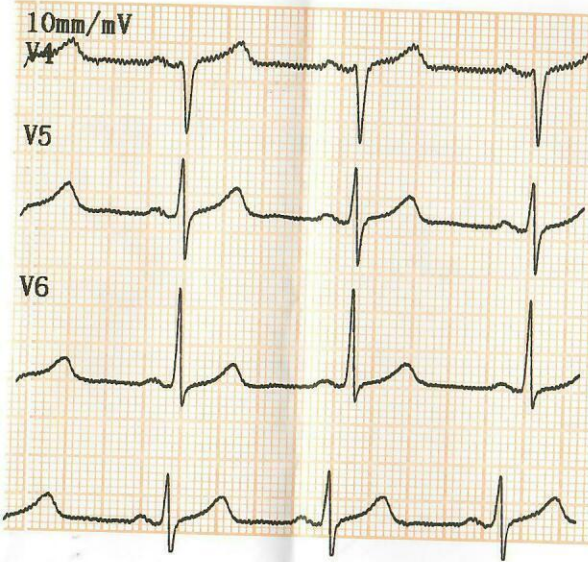

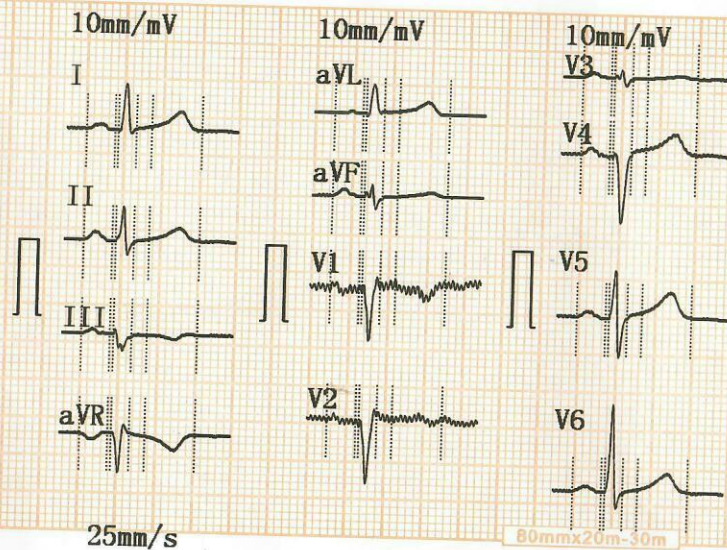

medvie
1970-03-03 22:52
ID: _____
Nom: _____
Sexe: _____ Âge: _____
Taille: _____ cm Poids : _____ kg
SYS: _____ mmHg
DIA: _____ mmHg

FC [bpm]: 65
Intervalle PR [ms]: 167
Durée P [ms]: 150
Durée QRS [ms]: 95
Durée T [ms]: 265
QT/QTc [ms]: 440/460
Axe P/QRS/T [deg]: 51.7/-8.3/19.9
R(V5)/S(V1) [mV]: 0.62/0.00
R(V5)+S(V1) [mV]: 0.62

<< Conclusions >>

Ryth. sinusoïdal norm. ;
Dévia. ax. gcbe modérée;

****Le rapport doit être confirmé par un médecin****

Mme DIOF. PATTI Aude Bintou
42 ans.
Sexe: F.

Médecin _____